

FIG. 1

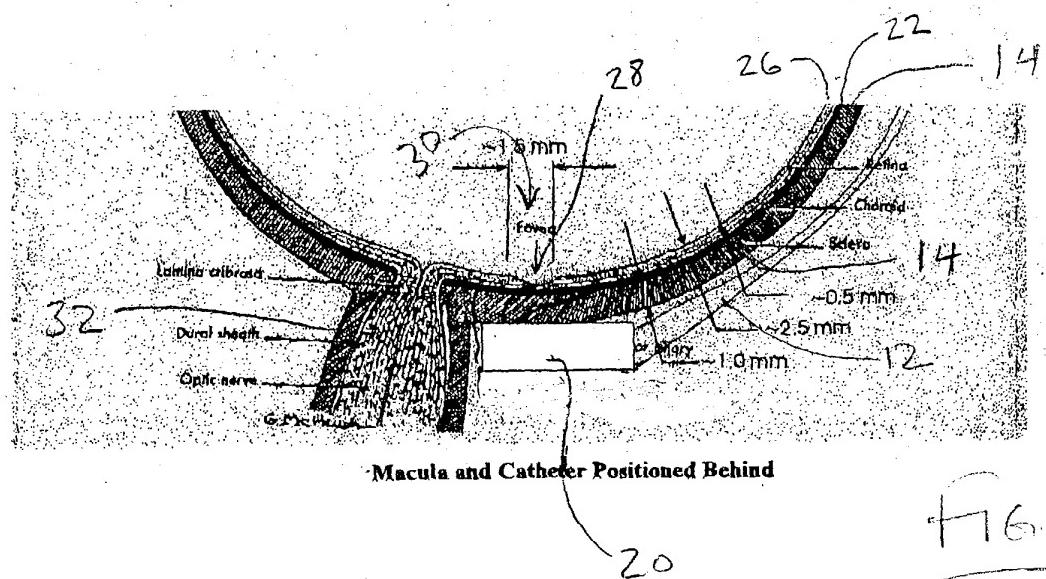

FIG. 2

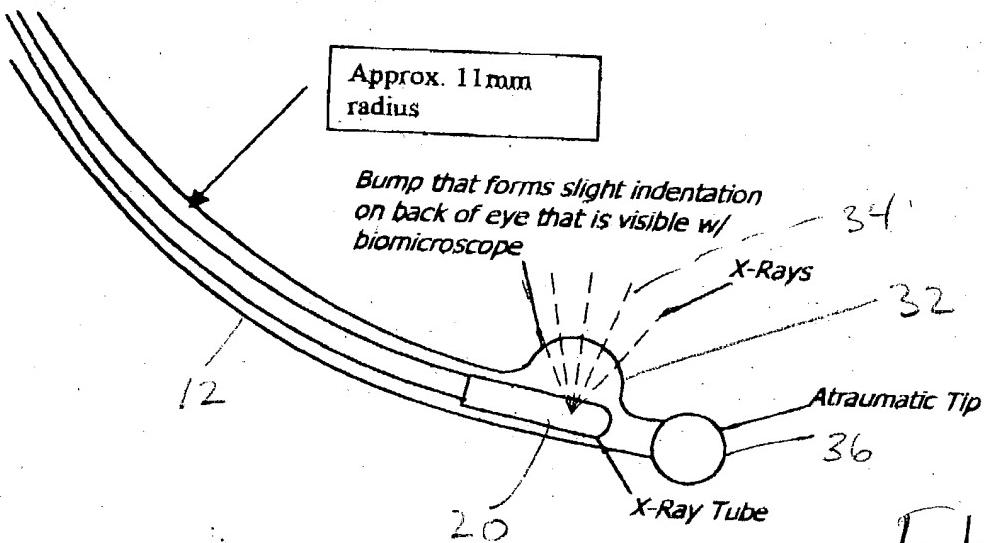

FIG. 3



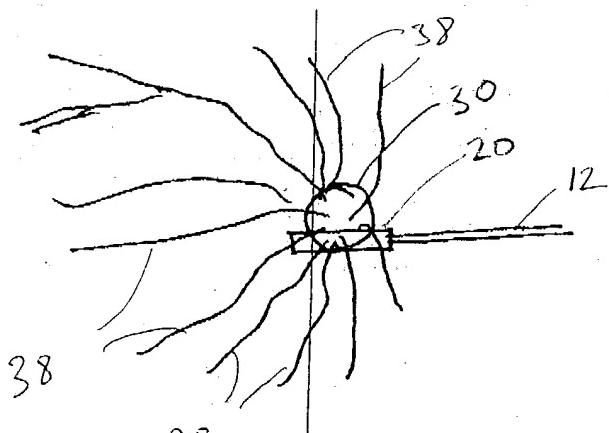

X-ray Source Positioned
INCORRECTLY BEHIND THE
MACULA AS SEEN FROM
THE FRONT OF THE EYE

FIG. 4

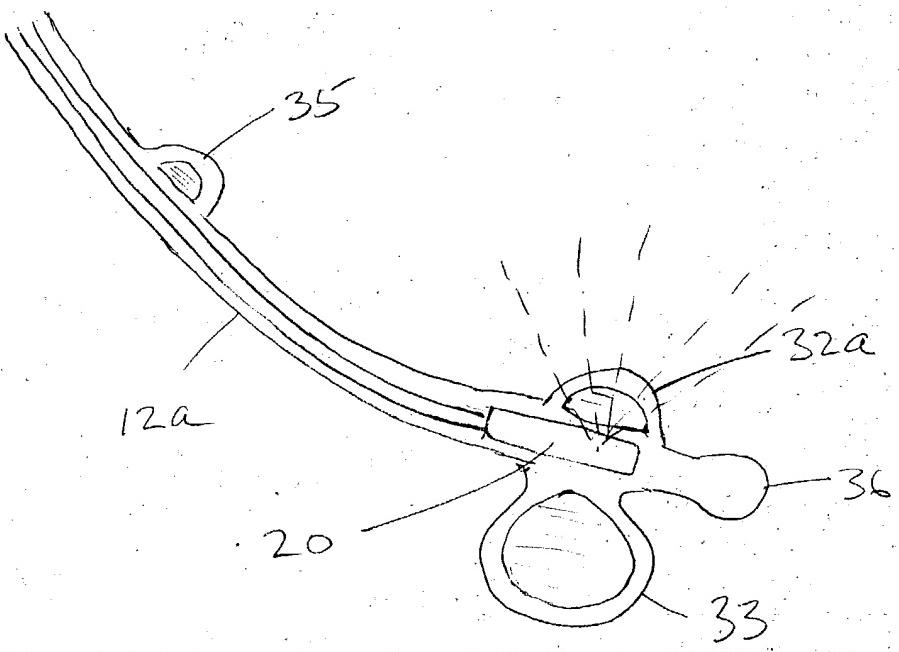

FIG. 3A

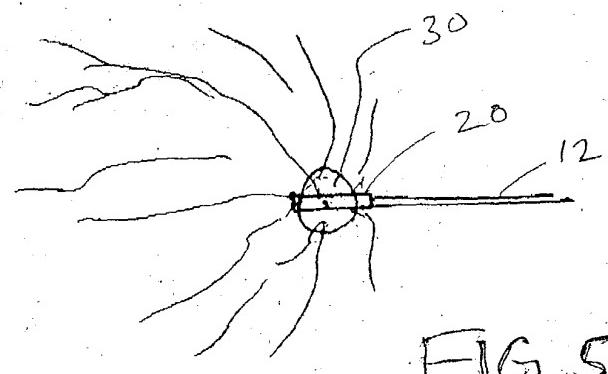

FIG. 5

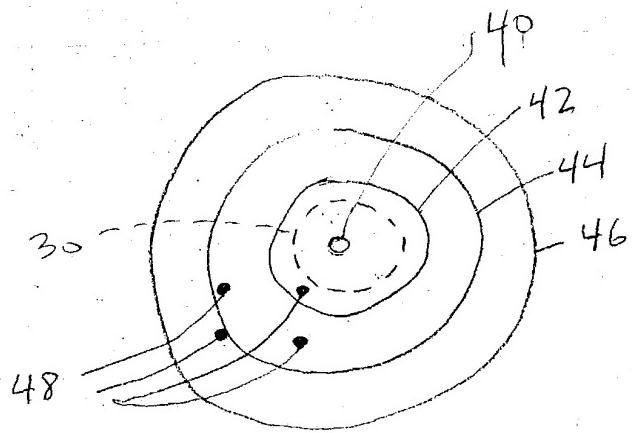

FIG. 6

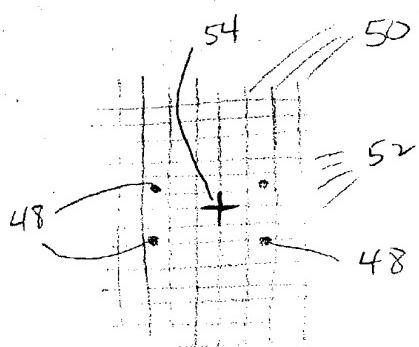

FIG. 7

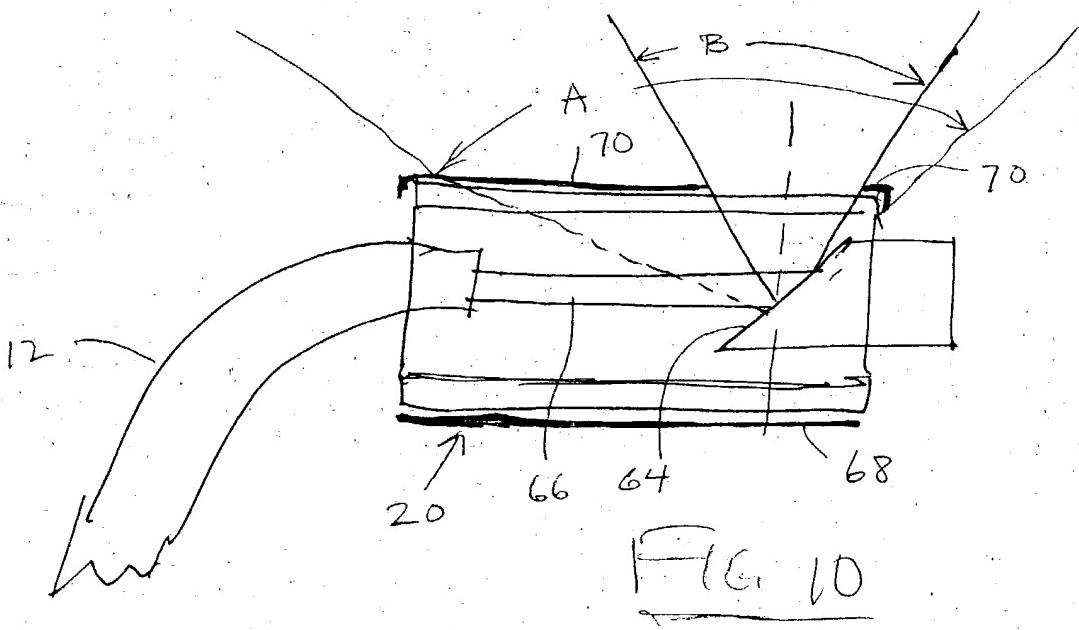

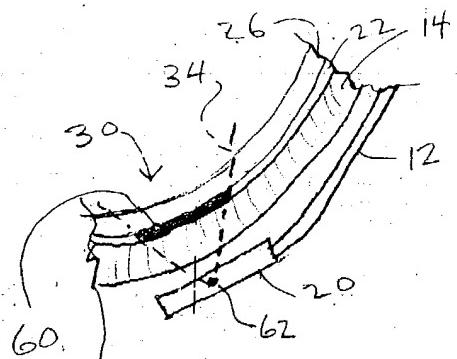

FIG. 9

X-ray PATTERN Frame
X-ray SOURCE Positioned
behind the X-ray
masking

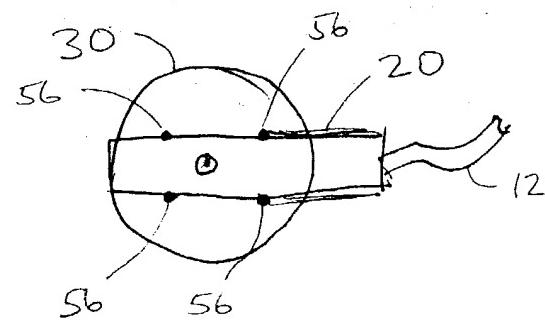

FIG. 8

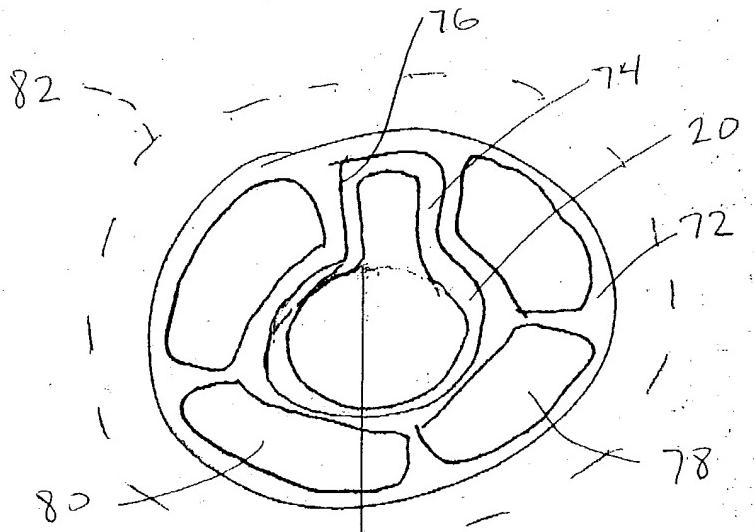

FIG. 11

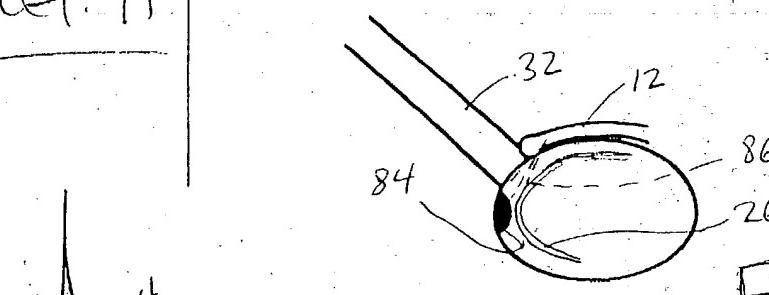

FIG. 12

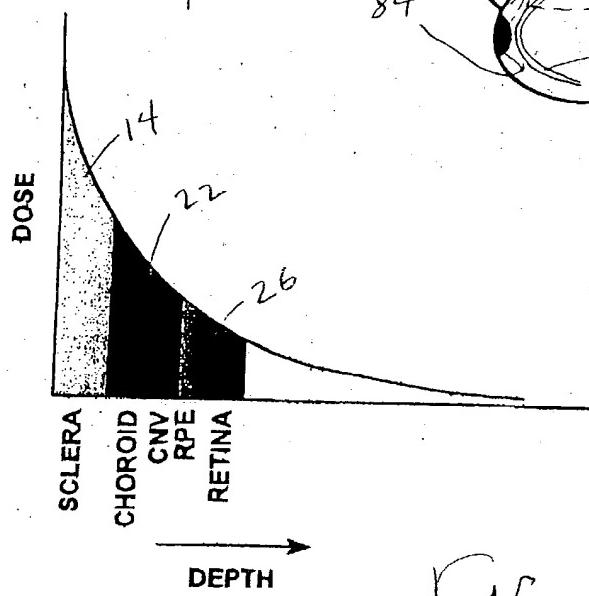

FIG. 13